

THIS IS UNUSUAL CARIES



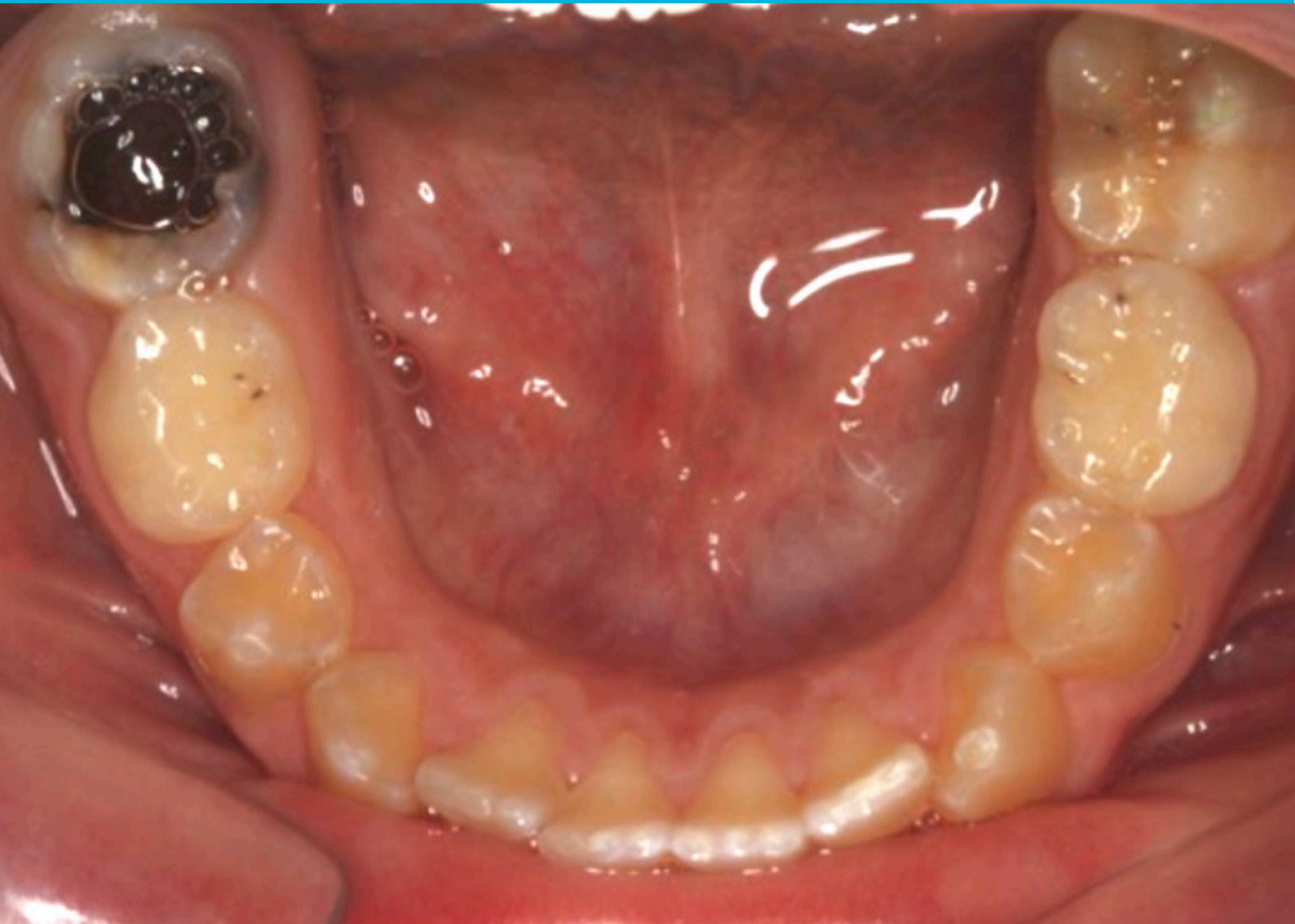

IS THIS NORMAL CARIES OR INSTEAD MOLAR HYPOMINER THAT HAS PROGRESSED TO CARIES?

Is it unusual that one adult molar (46) has advanced caries?

- *does the contralateral molar show obvious signs of caries?*
- *do the primary molars suggest a history of severe caries?*
- *is the oral hygiene and gingival status indicative of normal caries?*