

# THIS IS A CHRONOLOGICAL DEFECT



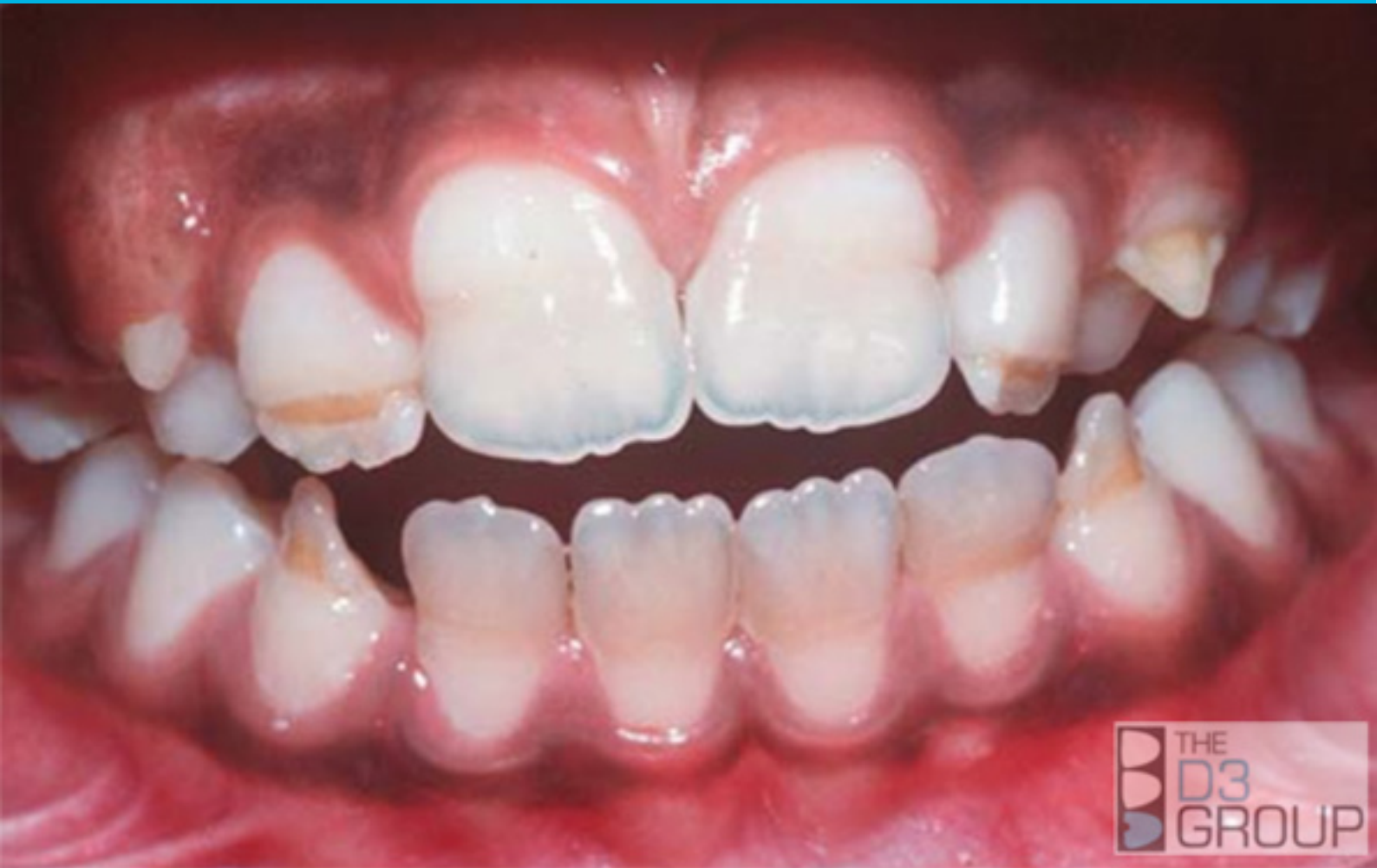

## A CHRONOLOGICAL D3 ATTRIBUTABLE TO CHRONIC RENAL FAILURE IN INFANCY

This 12-year-old suffered a severe medical insult (chronic renal failure) as a 1-year-old.

- *linear enamel hypoplasias involving incisors and canines, symmetrical in both arches*
- *characteristic difference in developmental timing for upper first and second incisors*

Reproduced with permission from Lucas et al. (2005), *Pediatric Nephrology*, 20, 1388-94